Integrated Image Guided Diagnosis and Therapy

Timothy Ryken, MD



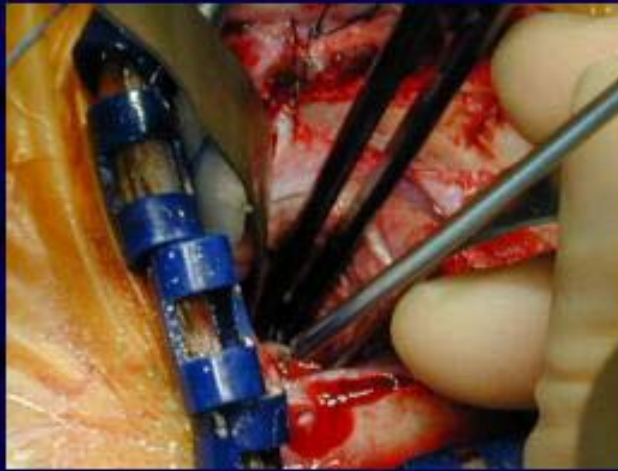

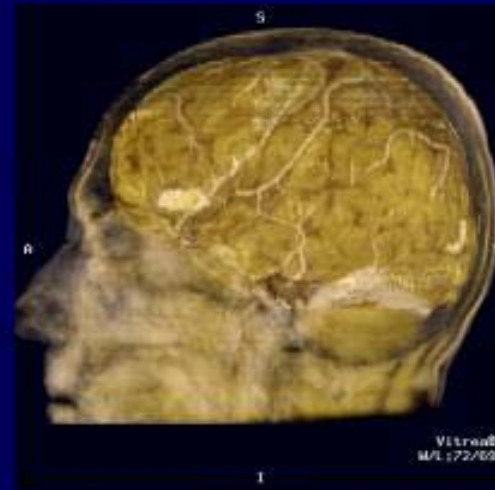

Brain Tumor Treatment Group
Molecular Neurosurgery Laboratory
Department of Neurosurgery
Holden Comprehensive Clinical Cancer Center
University of Iowa Hospitals and Clinics

Primary Malignant Brain Tumors

15,000 to 20,000 per year (USA)



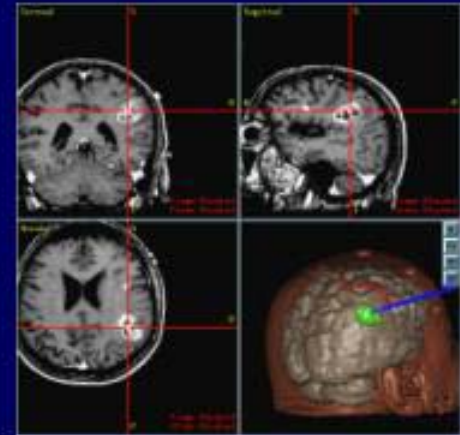

(Iowa 250 per year)



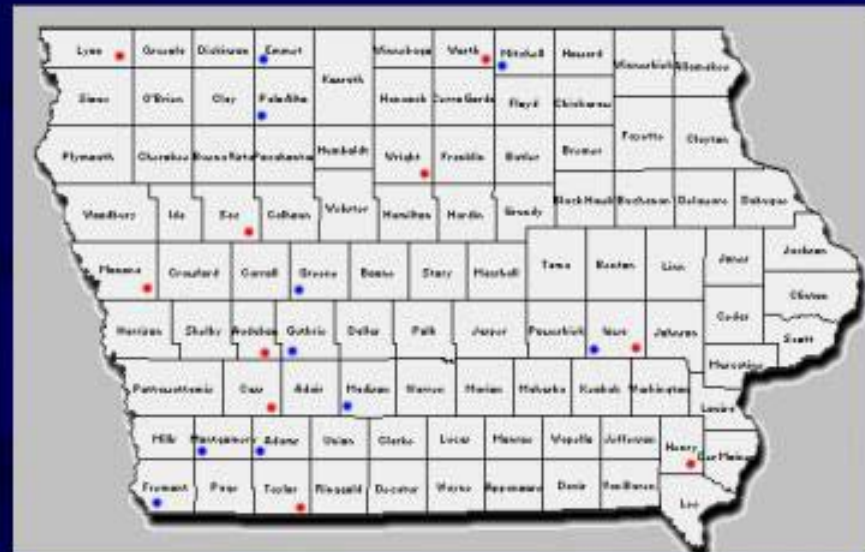

Malignant Glioma Incidence (per capita by county)
Red – Top Ten 1974-1985 Blue – Top Ten 1984-1995

1884

Primary Glial Tumors: General Survival Trends



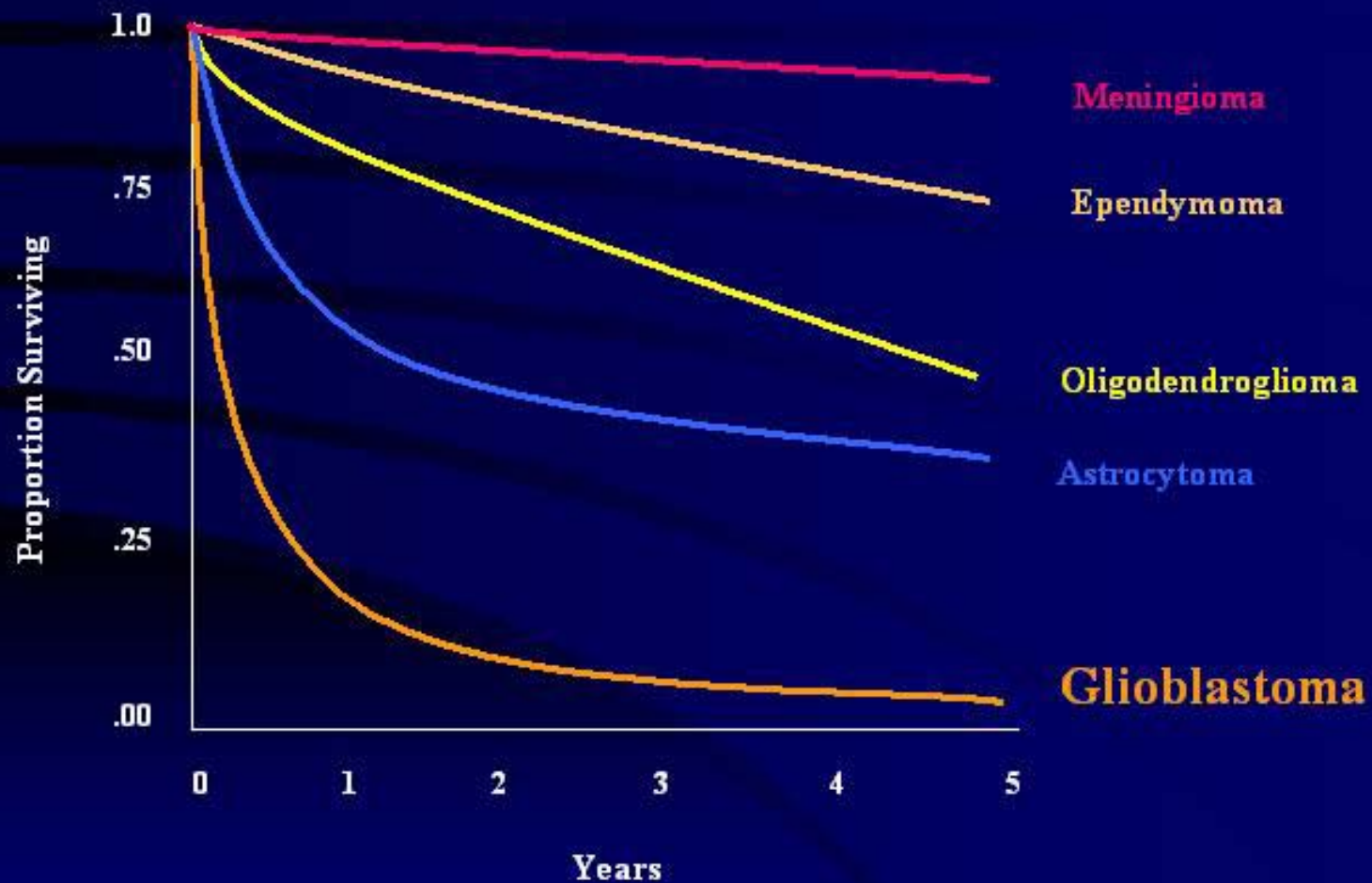

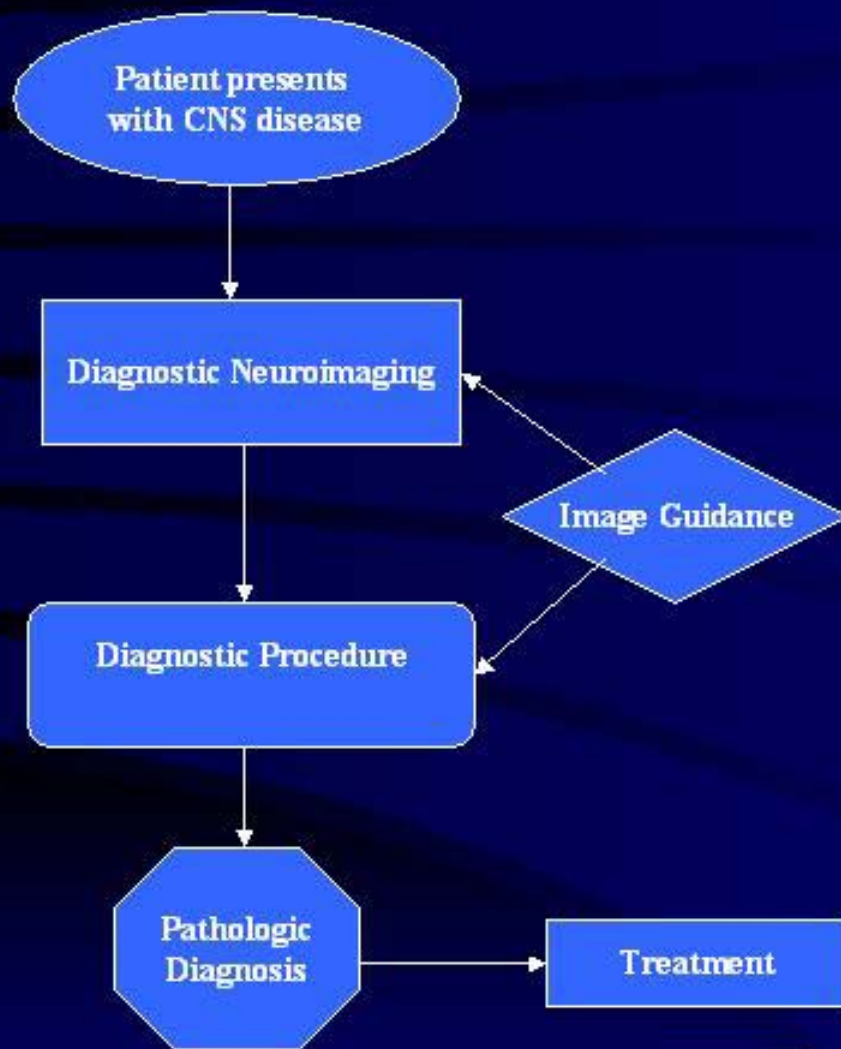

1995



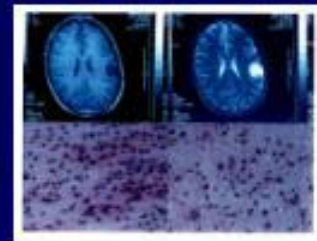

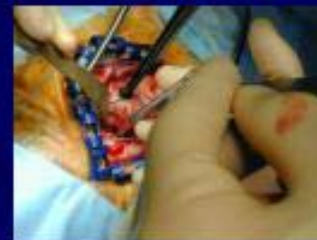

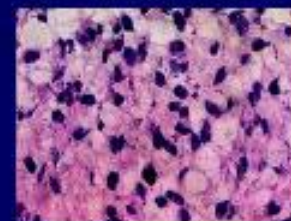

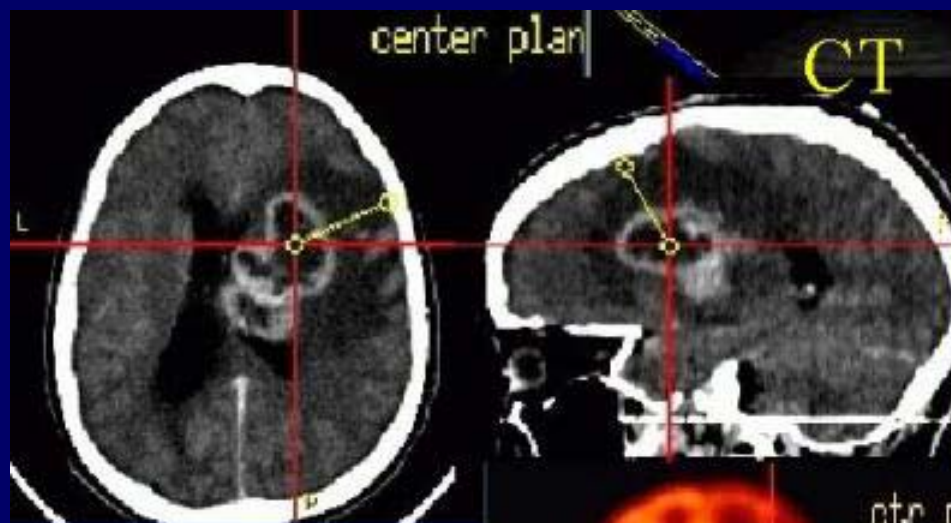

CENTER OF LESION BIC
CT, PET, & MRI

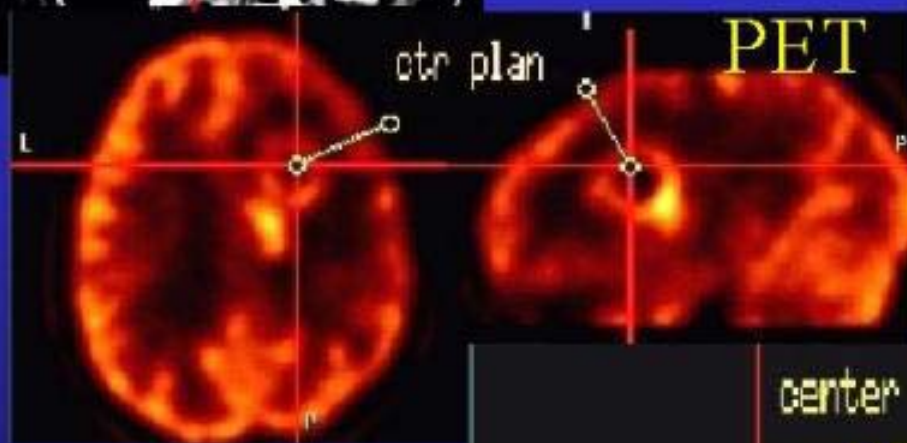

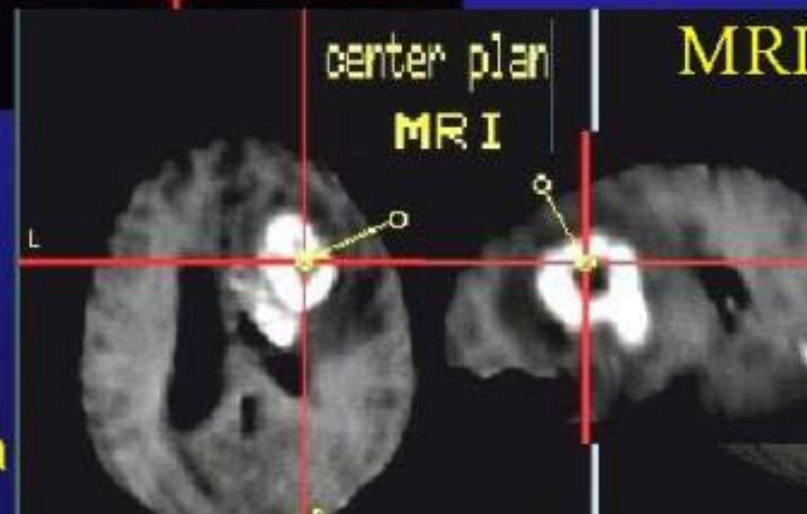

Patient 3-JR: Glioblastoma

Imaging: Magnetic Resonance Spectroscopy

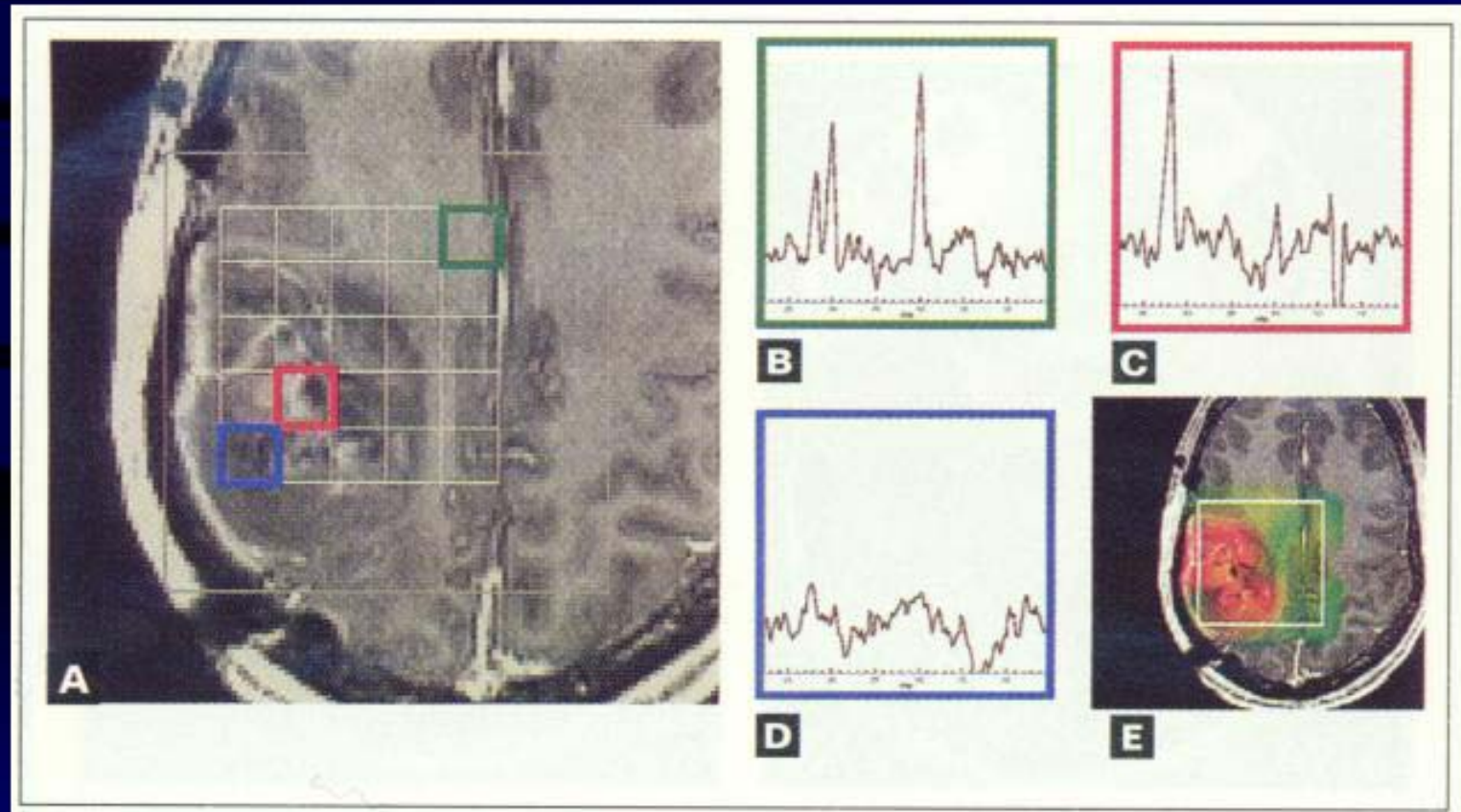

MRI – Functional Mapping

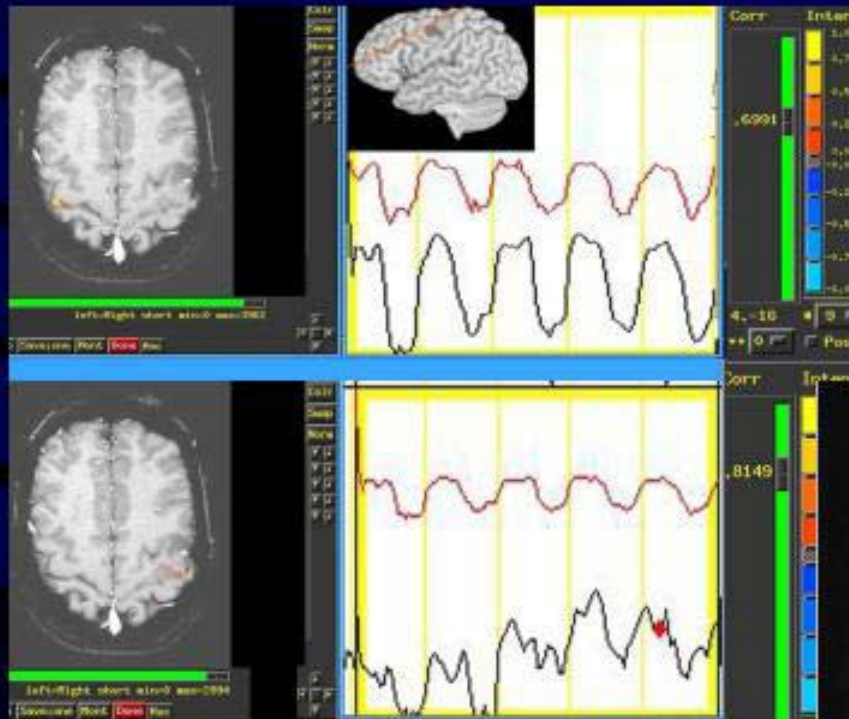

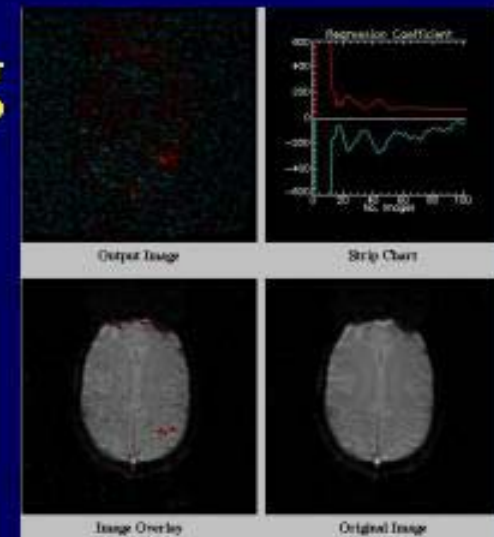

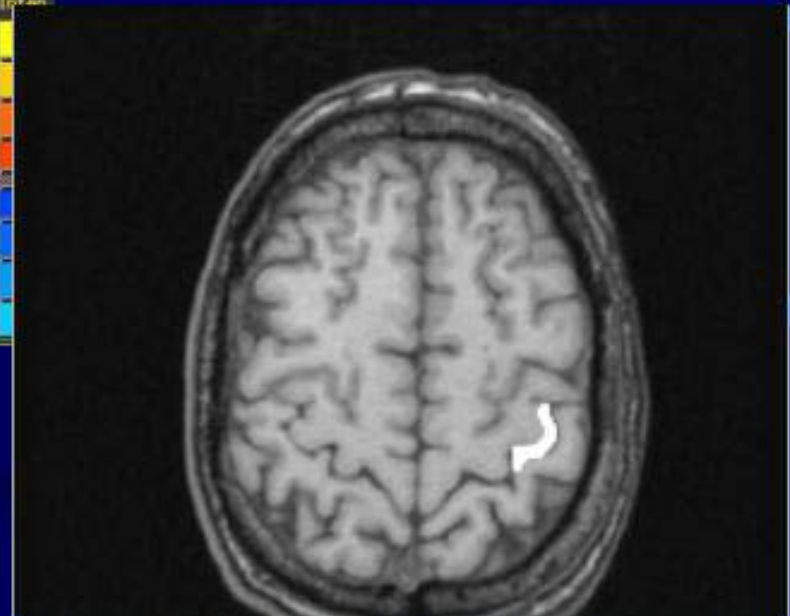

(Whoops !)





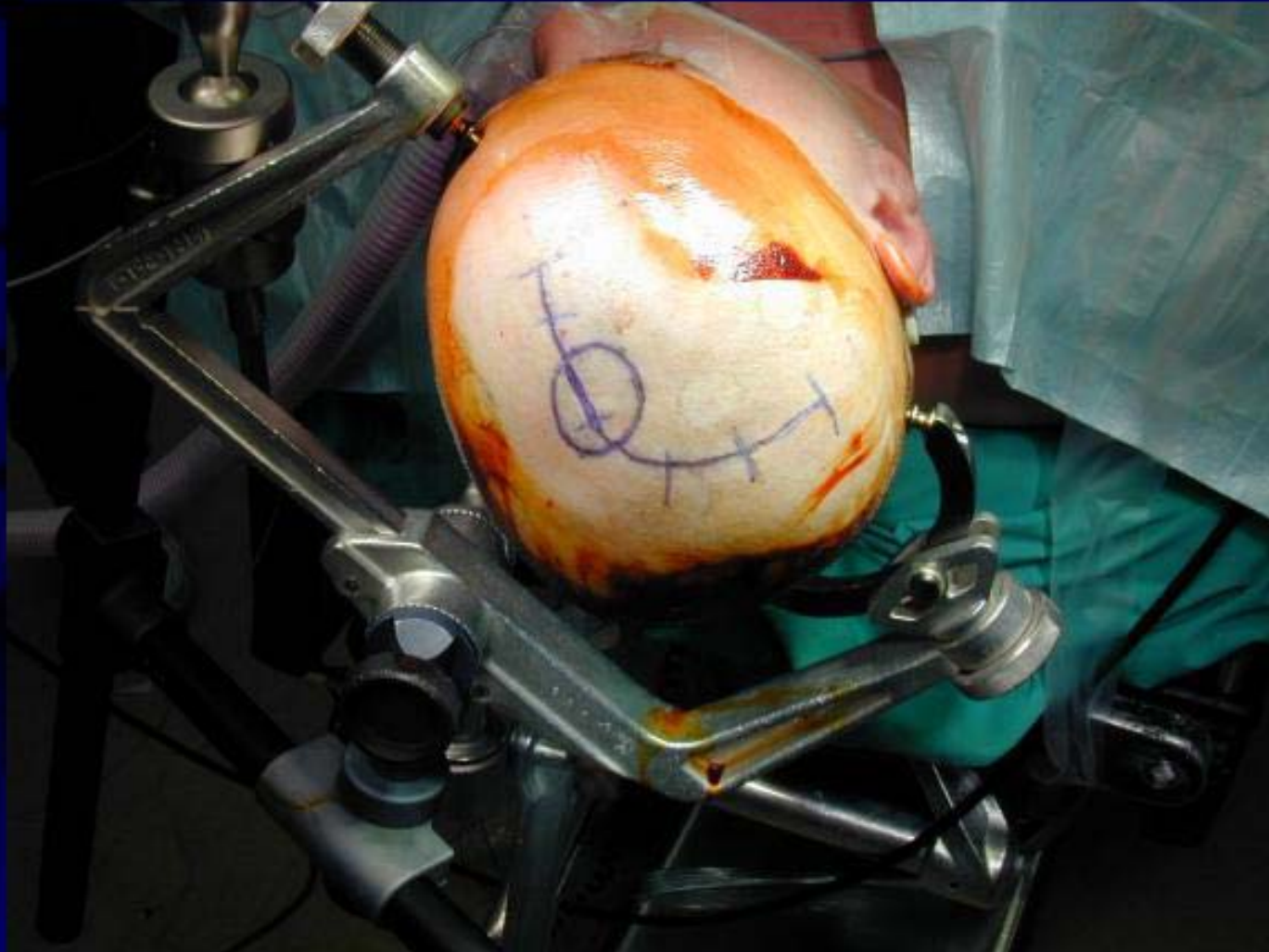

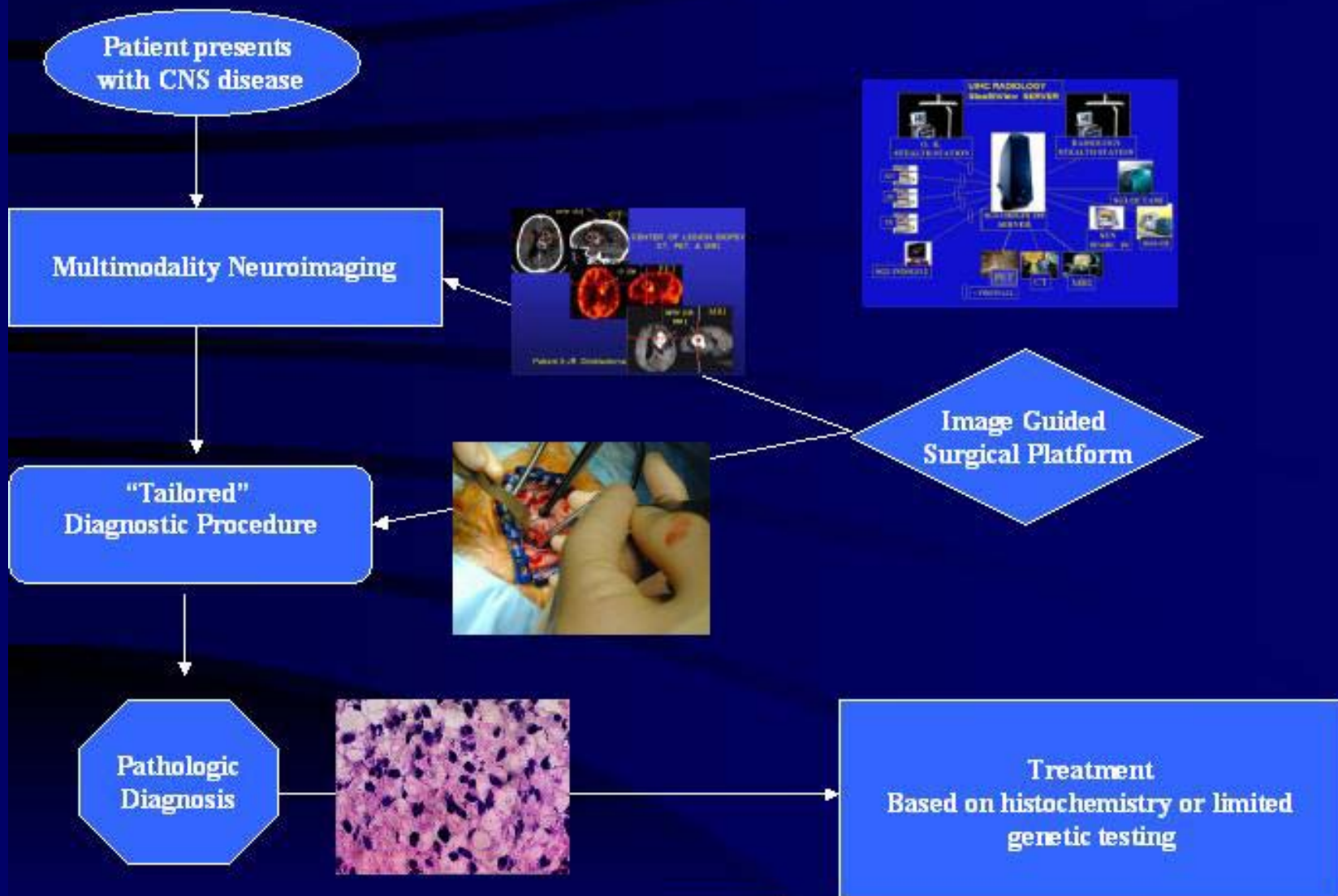

2002



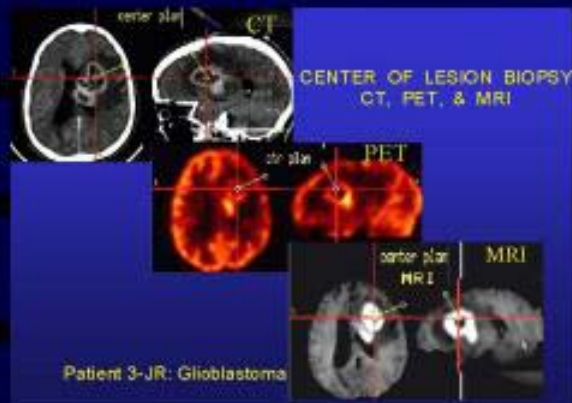

Need for:

**Clinician-friendly tools for
integration
of multimodality images**

Multi-modality Imaging

Preoperative planning

Anatomical based trajectories

Advanced trajectories

Functional MRI

Electrocorticography

MR spectroscopy

PET

Target selection (multi-modality)

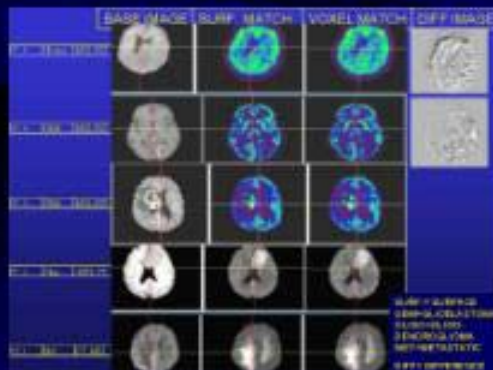

Image-guided Neurosurgical Treatment Platforms



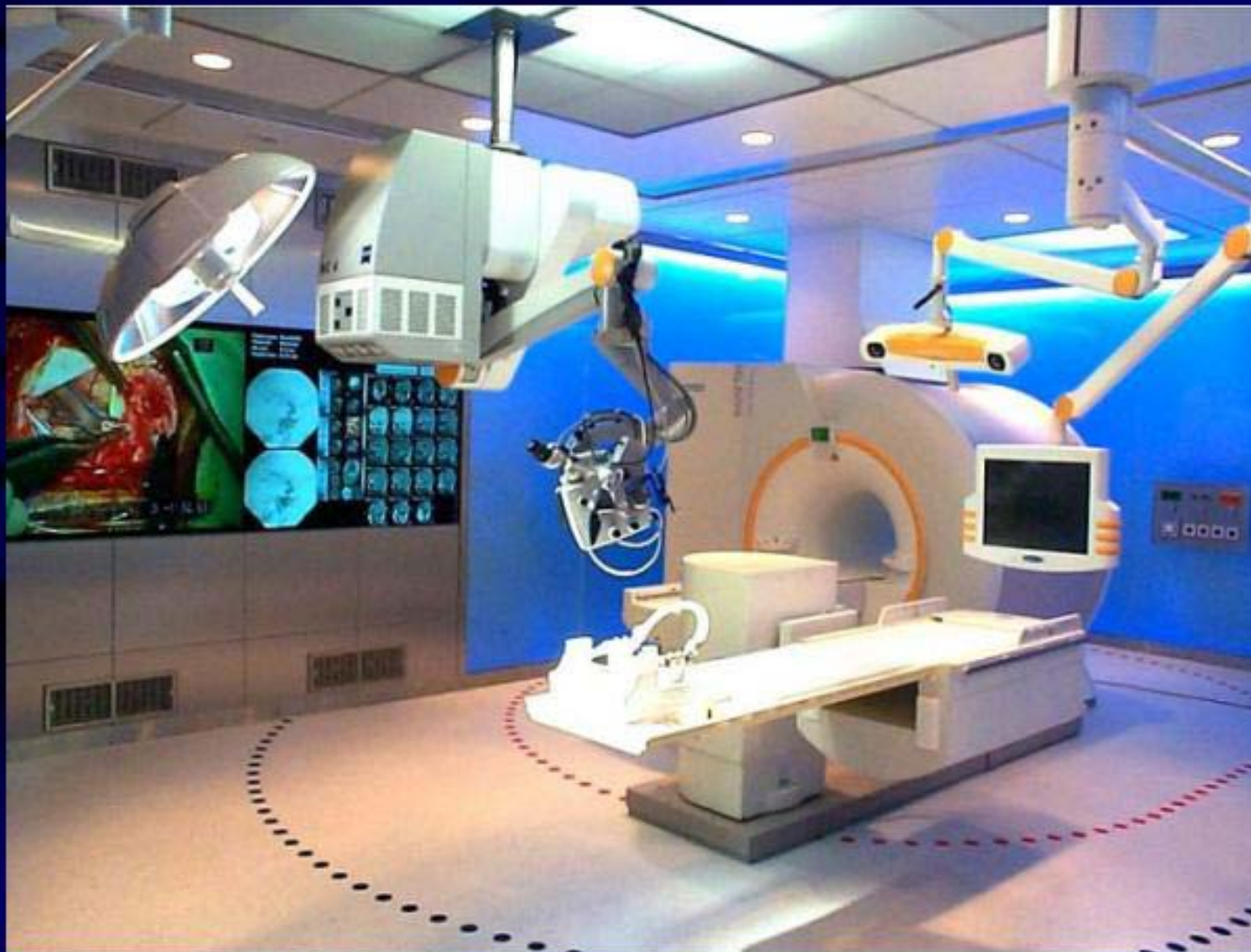

University of Iowa
(circa – 2001)



Ultrasound-linked image guided navigation



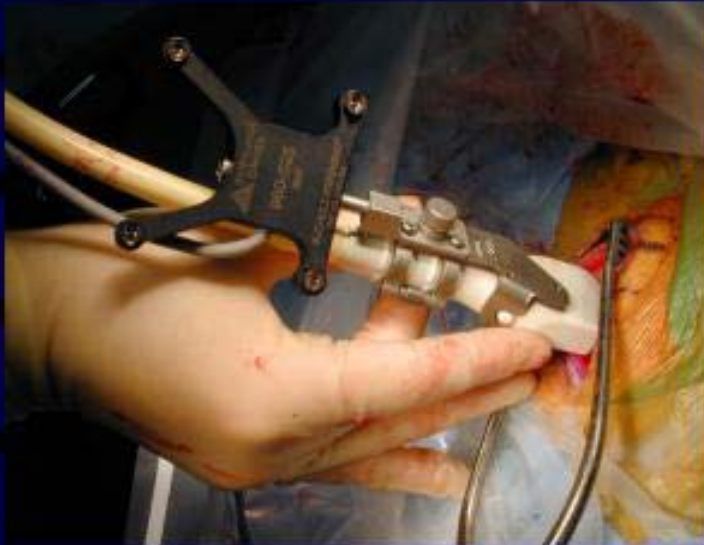

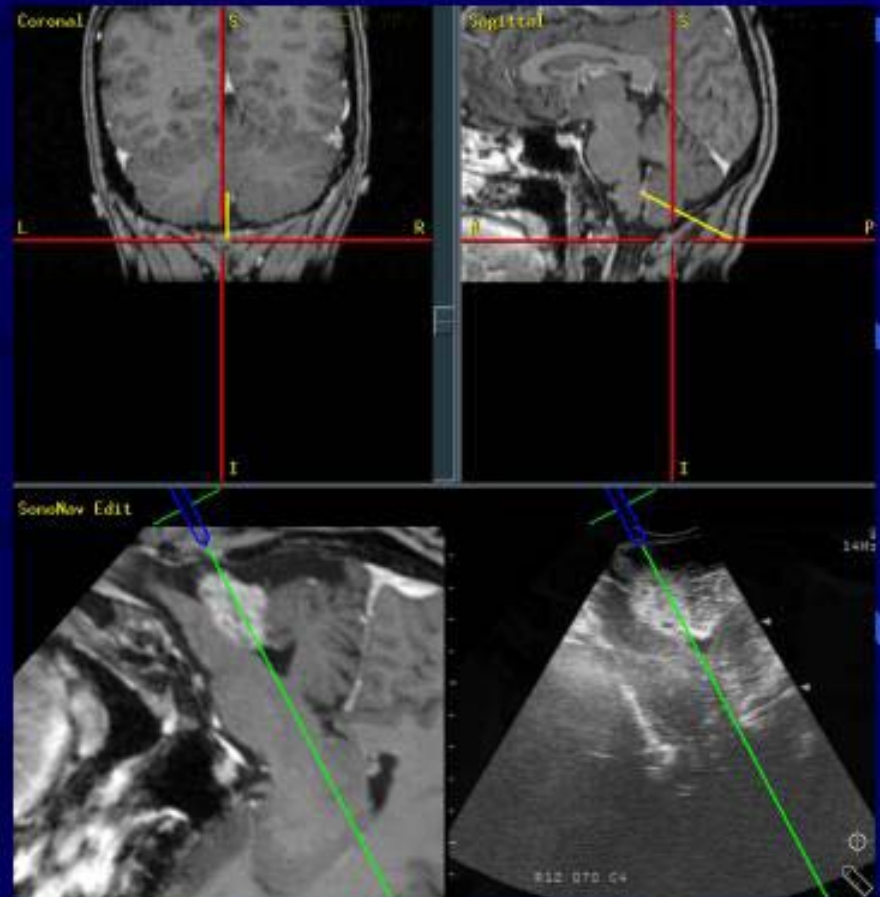

Ultrasound-linked image guided navigation



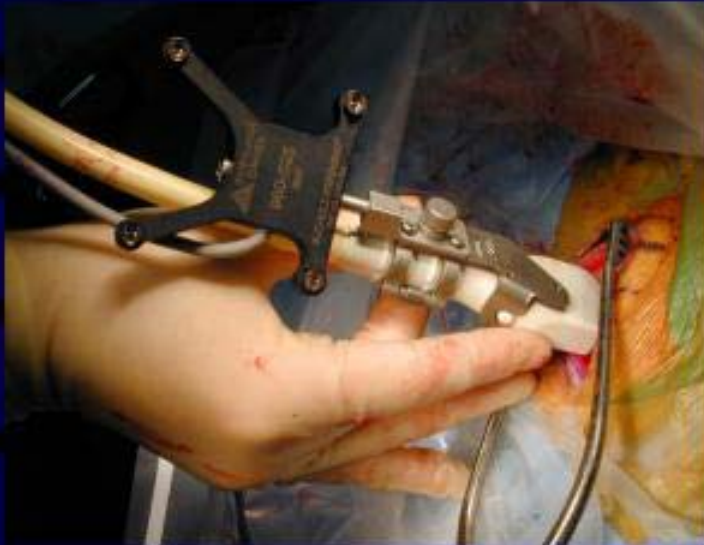

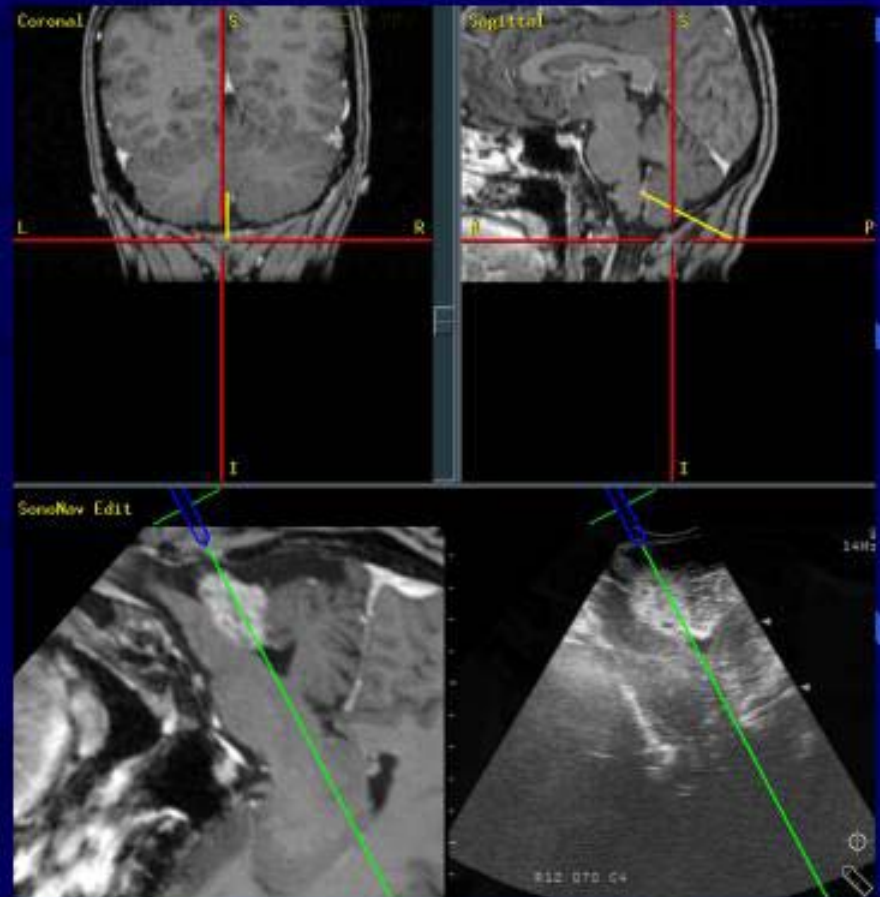

Ultrasound-linked image guided navigation



Pre-resection assessment



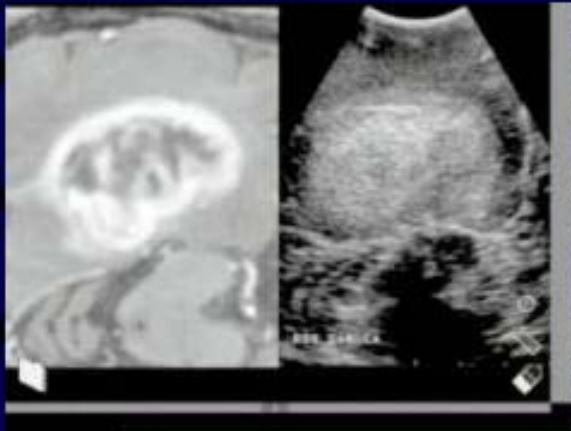

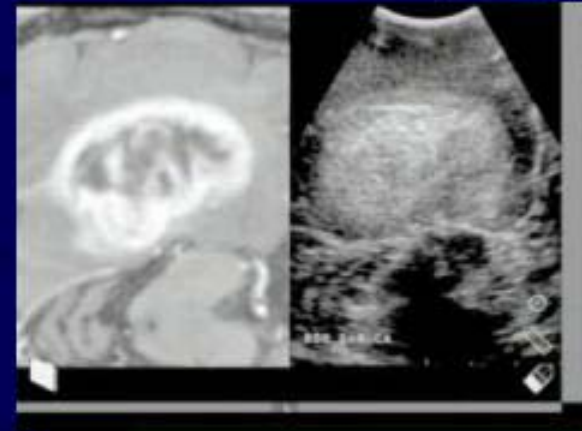

Intraoperative shift



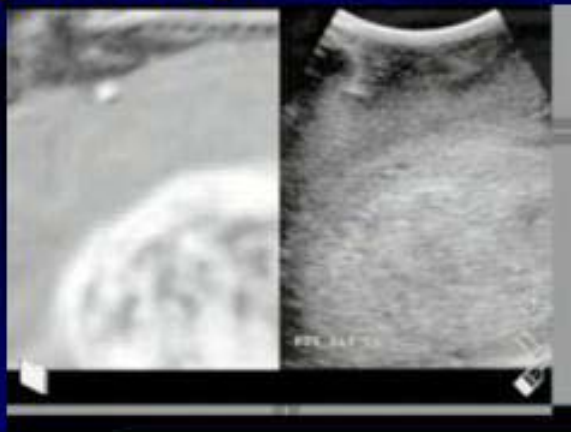

Resection assessment



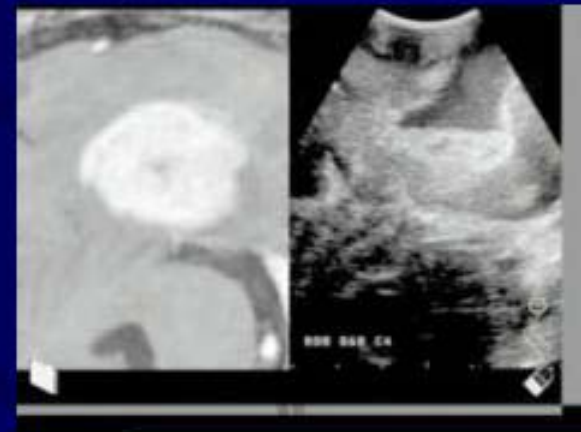

Image fusion – fMRI, MRI, US



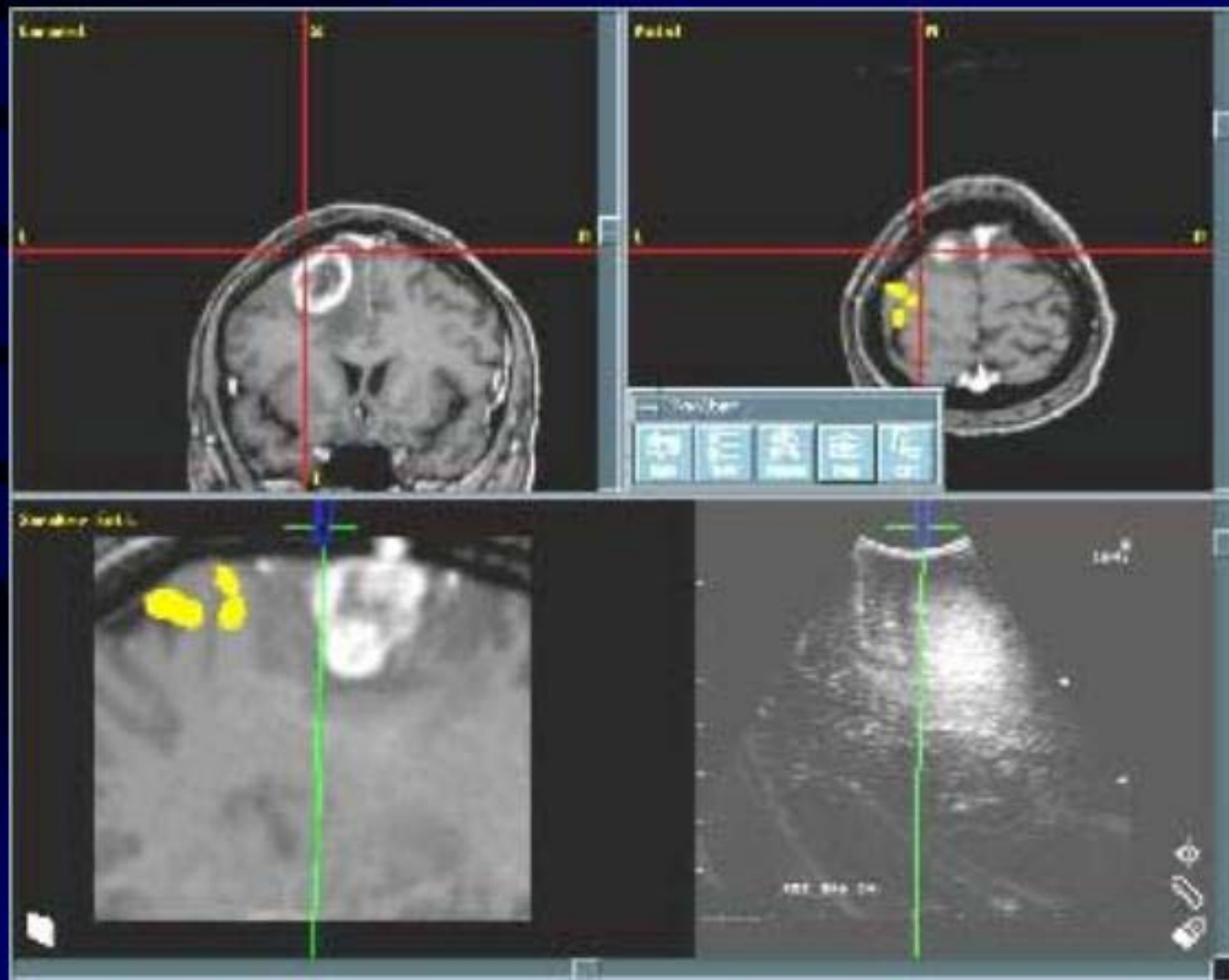

Classification Systems



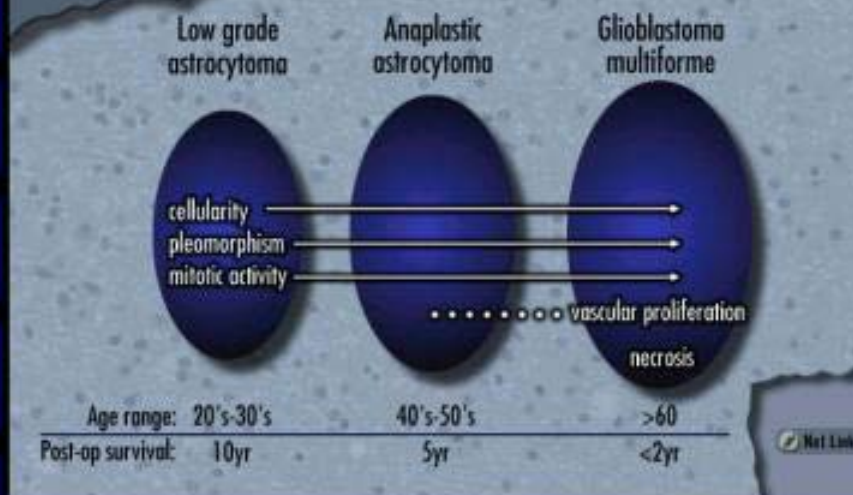

Gross Pathology:



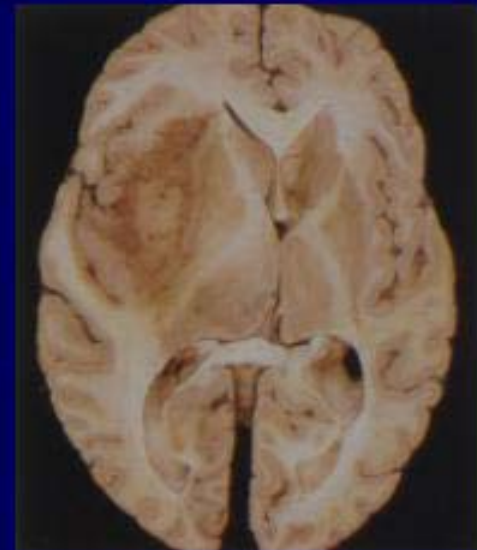

Histopathology:



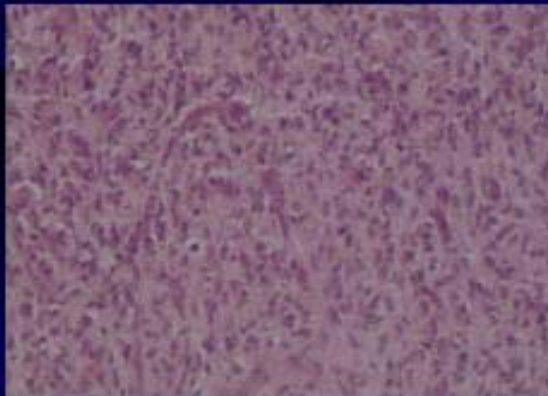

Anaplastic Astrocytoma

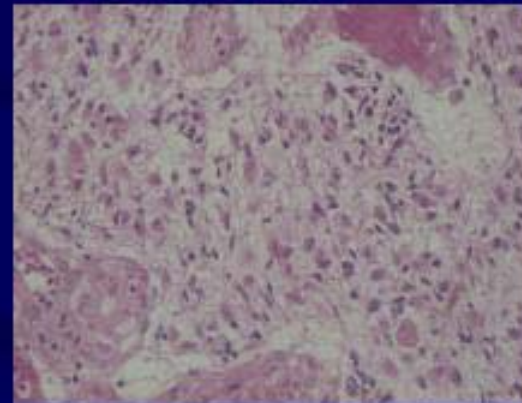

Glioblastoma

X-Cyt Project

(Nick Street, Ph.D. – University of Iowa)

Digitized Image



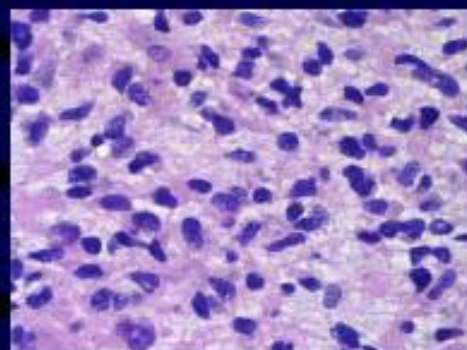

Segmented Cell Nuclei

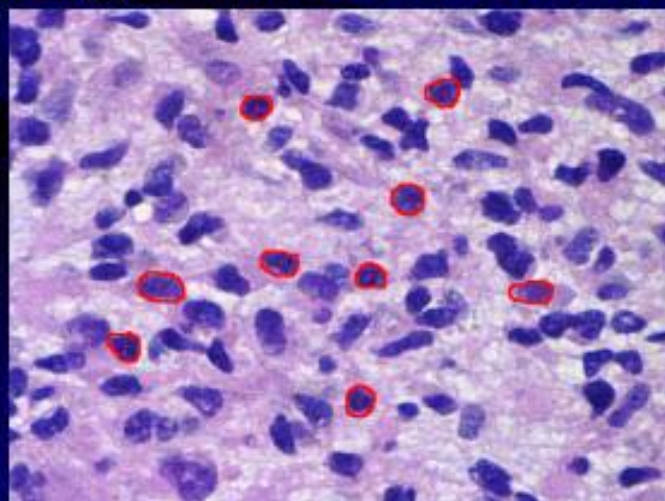

Image Analysis

TABLE 1. DIAGNOSTIC FEATURES

	BENIGN (n=39)		MALIGNANT (n=27)	
	Mean	SD	Mean	SD
Mean Radius (µm)	11.7852 ±	2.0901	11.7714 ±	1.7073
Mean Texture	17.2192 ±	4.285	27.7285 ±	9.7497
Mean Perimeter (µm)	76.3515 ±	14.0874	78.0541 ±	12.3022
Mean Area (µm ²)	455.4103 ±	196.6025	434.4111 ±	128.6403
Mean Smoothness	0.1043 ±	0.0163	0.1192 ±	0.015
Mean Compactness	0.1045 ±	0.0567	0.174 ±	0.0733
Mean Concavity	0.0888 ±	0.0589	0.1217 ±	0.0593
Mean Concave Points	0.043 ±	0.027	0.0668 ±	0.0322
Mean Symmetry	0.2012 ±	0.0292	0.223 ±	0.0287
Mean Fractal Dimension	0.067 ±	0.0077	0.0756 ±	0.0079
SE Radius (µm)	0.5237 ±	0.4828	0.4137 ±	0.1327
SE Texture	0.7324 ±	0.3421	1.7877 ±	0.9776
SE Perimeter (µm)	3.6096 ±	3.3335	3.0572 ±	0.967
SE Area (µm ²)	45.431 ±	55.4046	31.3467 ±	14.1543
SE Smoothness	0.008 ±	0.0018	0.0064 ±	0.0013
SE Compactness	0.027 ±	0.0183	0.0314 ±	0.0096
SE Concavity	0.0347 ±	0.0246	0.0313 ±	0.0098
SE Concave Points	0.0115 ±	0.0053	0.012 ±	0.0024
SE Symmetry	0.0208 ±	0.0058	0.0194 ±	0.0029
SE Fractal Dimension	0.0041 ±	0.0019	0.0041 ±	0.0009
Extreme Value - Radius (µm)	15.0115 ±	3.6484	15.6822 ±	2.5923
Extreme Value - Texture	22.4664 ±	5.6151	43.6733 ±	16.6618
Extreme Value - Perimeter (µm)	99.2349 ±	25.3583	106.9496 ±	19.1705
Extreme Value - Area (µm ²)	733.2897 ±	422.0634	751.1593 ±	257.0683
Extreme Value - Smoothness	0.1678 ±	0.0225	0.1744 ±	0.0217
Extreme Value - Compactness	0.3437 ±	0.2065	0.5158 ±	0.168
Extreme Value - Concavity	0.3827 ±	0.2109	0.4741 ±	0.1549
Extreme Value - Concave Points	0.1375 ±	0.0445	0.1843 ±	0.0406
Extreme Value - Symmetry	0.3642 ±	0.065	0.4047 ±	0.0611
Extreme Value - Fractal Dimension	0.1033 ±	0.0225	0.1191 ±	0.0175

Note: SE = standard error; SD = standard deviation

Inductive Machine Learning

- Classification procedure uses linear programming
- Decision tree model to categorize new cases
- Accuracy determined by 10-fold cross-validation

“Malignancy” Index

- Limited training data set
- Total 66 samples
- 27 glioblastoma specimens
- 39 normal brain specimens
- Accuracy using Xcyt program was 92.4%



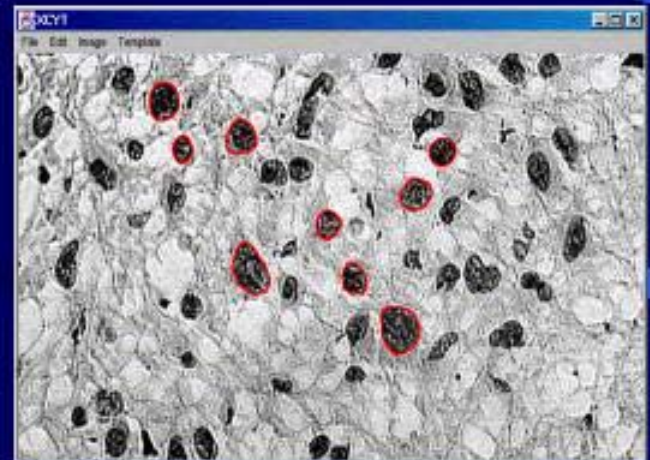

Digital Analysis of Radiographic Images

Create “smart software” -
resulting in a searchable
archive to assist in analysis



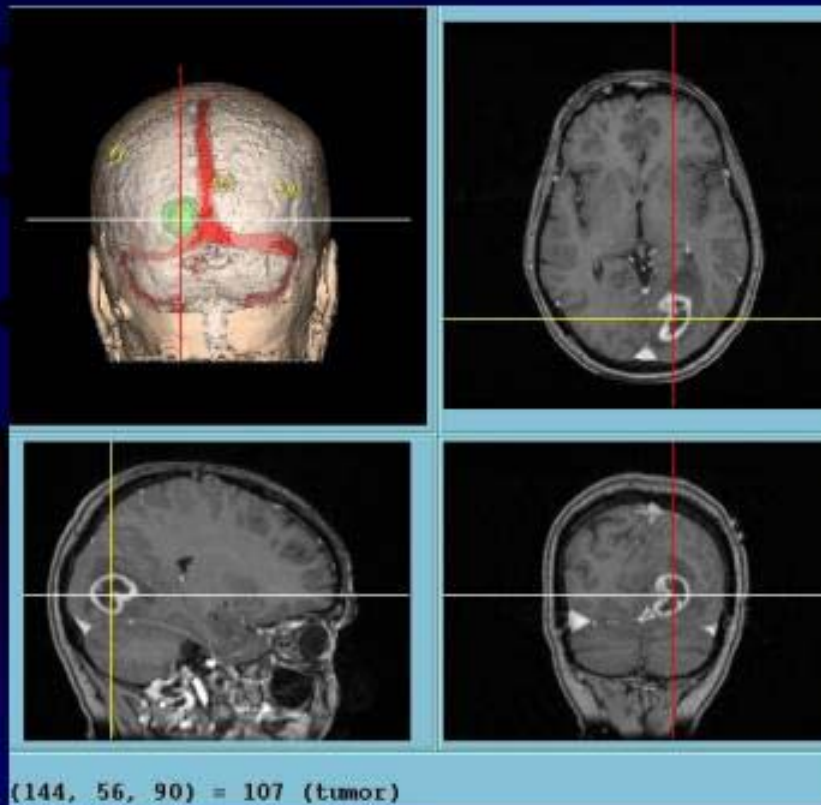

Diagnosis

Prognosis

Comparison of Multiple Patients all with Pathologic Diagnosis of Glioblastoma



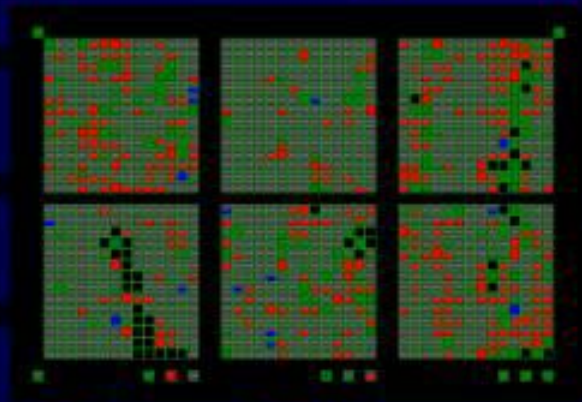

Patient GSR



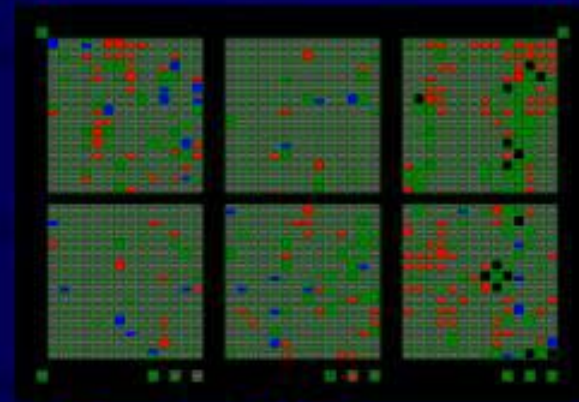

Patient RSC



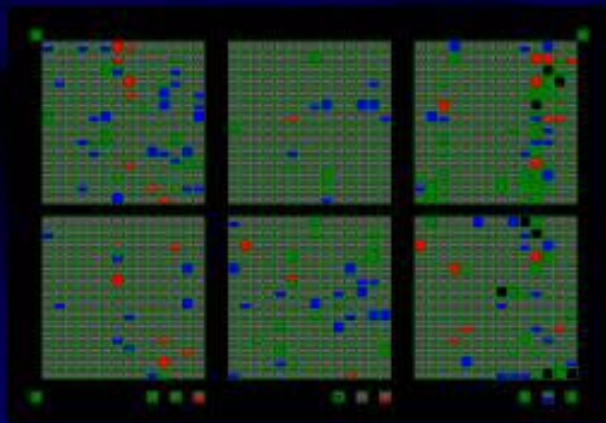

Patient TCW



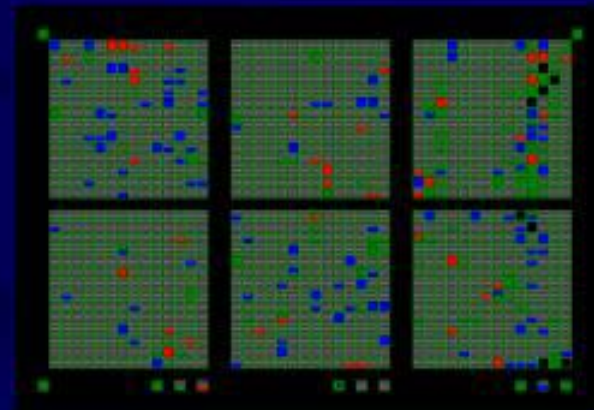

Patient KJE

Analysis of Digital Pathologic Diagnosis and Genetic Transcription Profiles in Patients with Malignant Glioma treated with Implantable BCNU

- 25 patients with malignant glioma
- Implanted with BCNU polymer
- Tumor tissue cultured and genetic transcription profile obtained
- Goal is to identify any trends in tumor response linked with gene expression
- Special interest in those undergoing reoperation



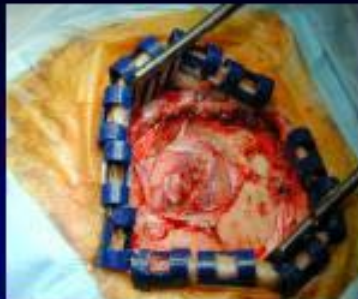

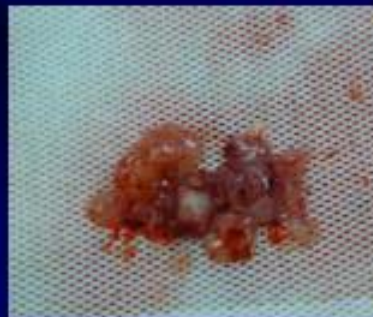

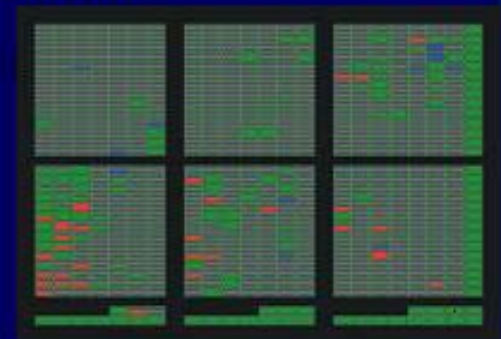

Analysis of Digital Pathologic Diagnosis and Genetic Transcription Profiles in Patients with Malignant Glioma treated with Implantable BCNU

- 25 patients with malignant glioma
- Implanted with BCNU polymer
- Tumor tissue cultured and genetic transcription profile obtained
- Goal is to identify any trends in tumor response linked with gene expression
- Special interest in those undergoing reoperation











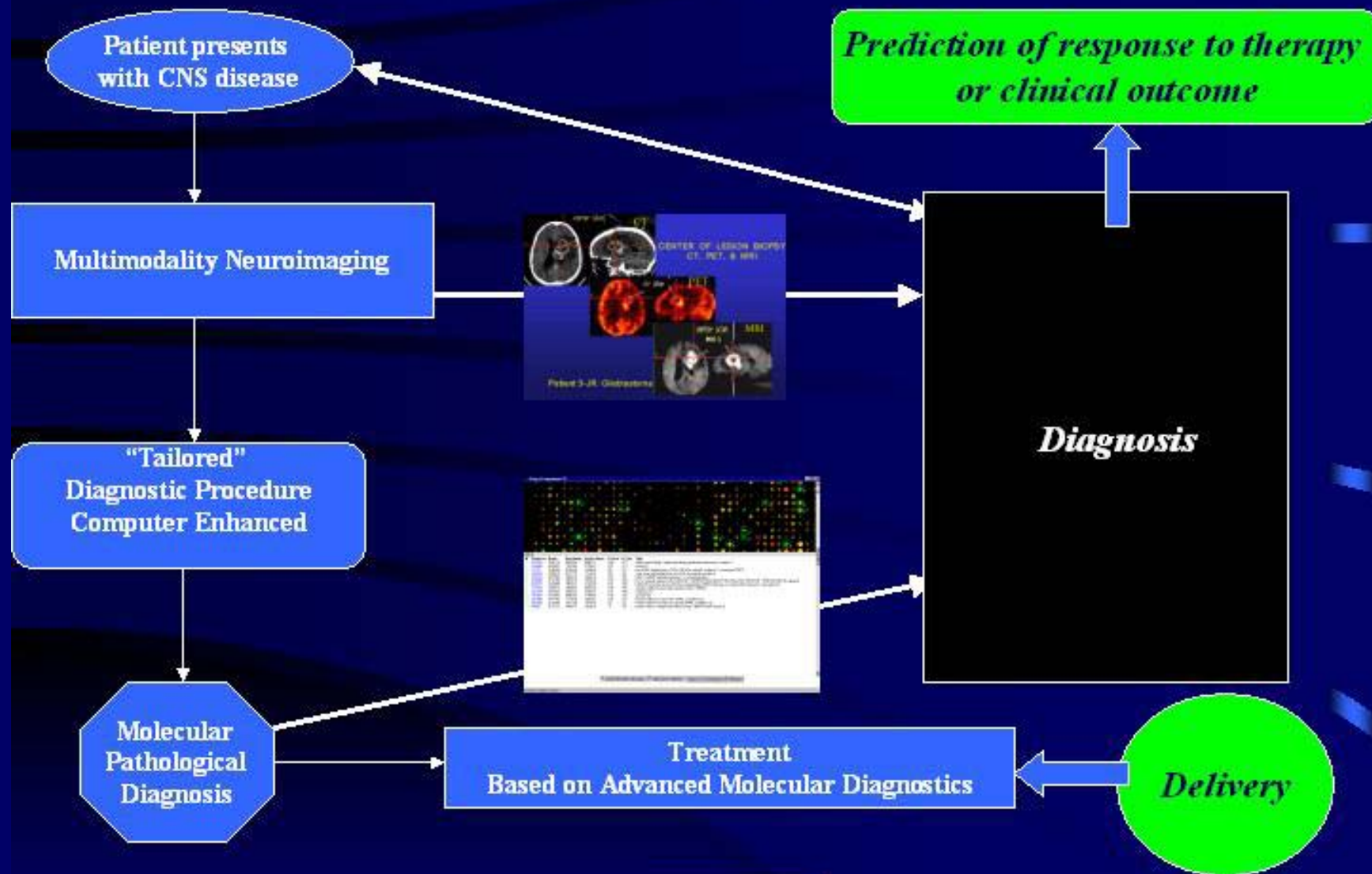

Delivery

- Image guided surgery
- Stereotactic radiosurgery
- Brachytherapy
- Local drug delivery
 - Polymeric delivery
 - Infusion
- Subselective arterial delivery



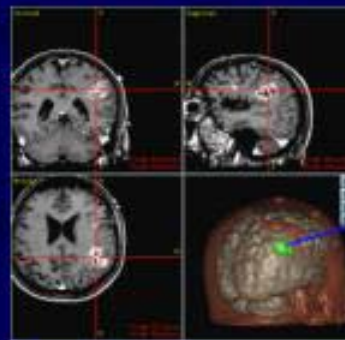

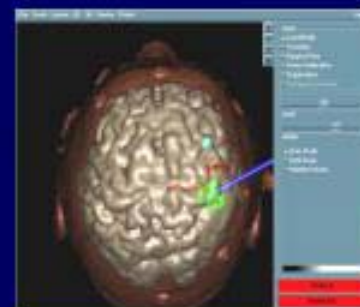

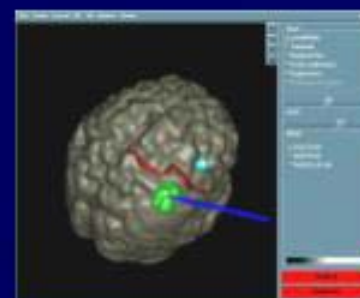

Stereotactic Radiosurgery

Framed
Frameless

Cranial
Extracranial



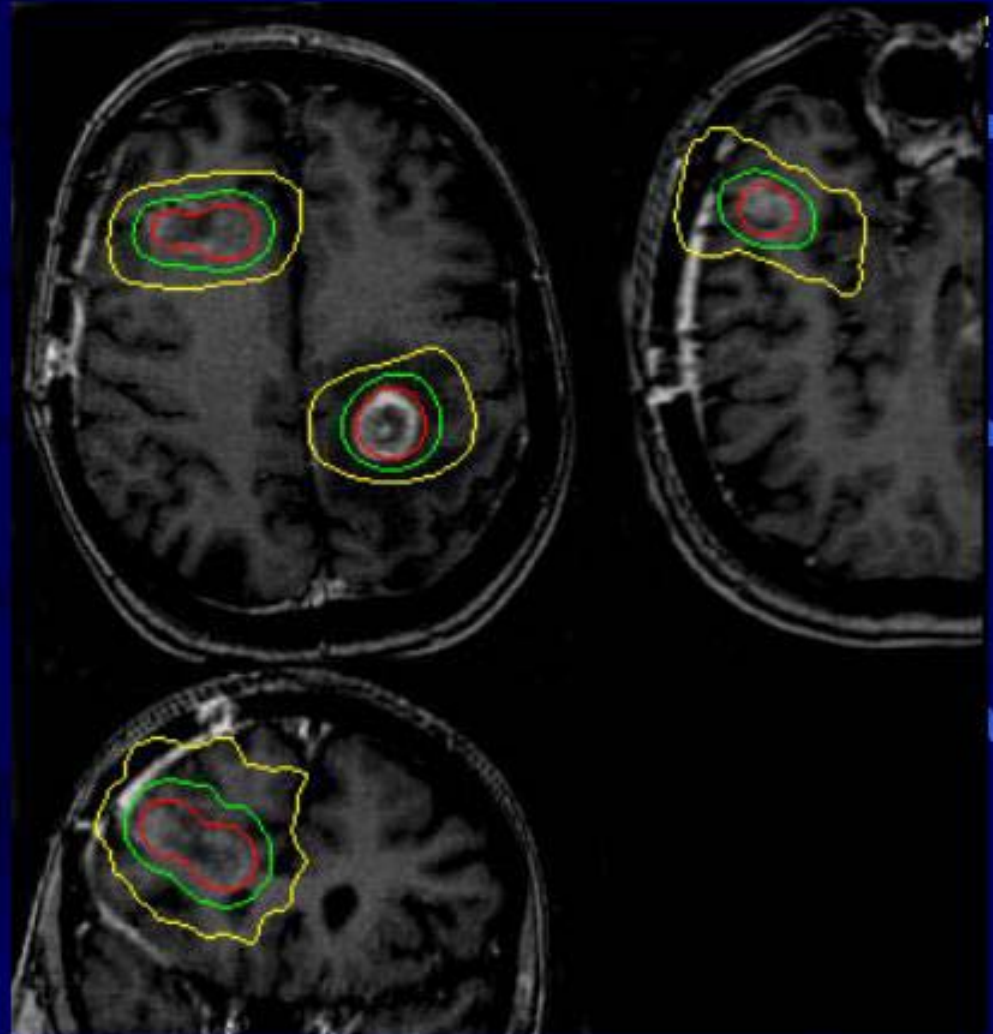

Gliasite — Brachytherapy Catheter

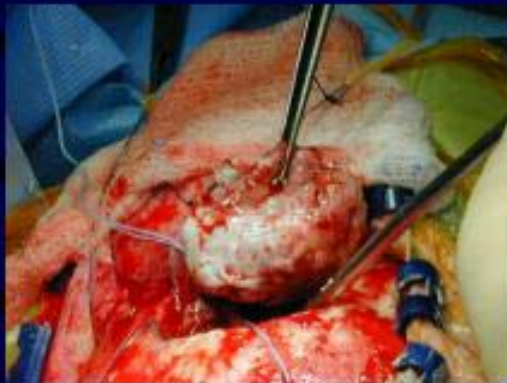

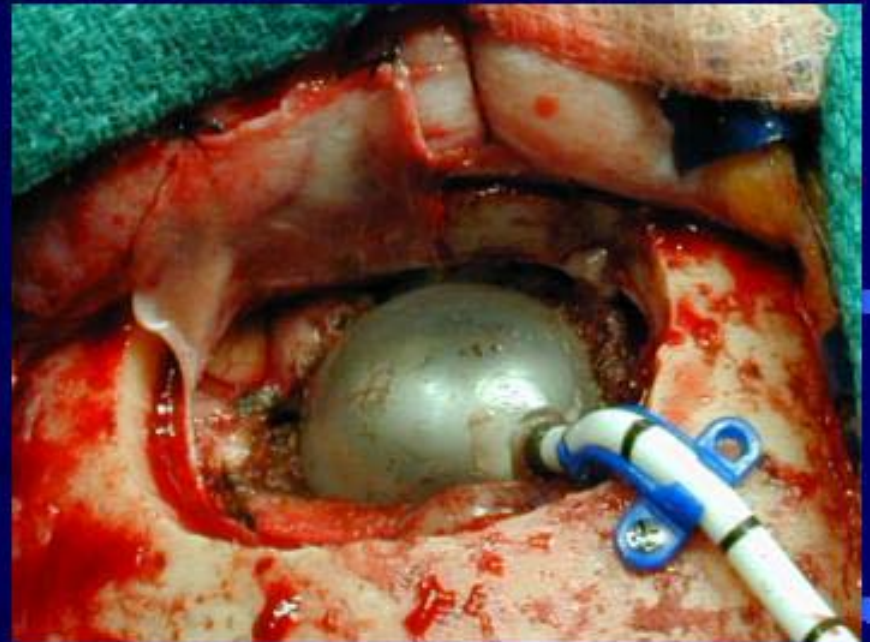

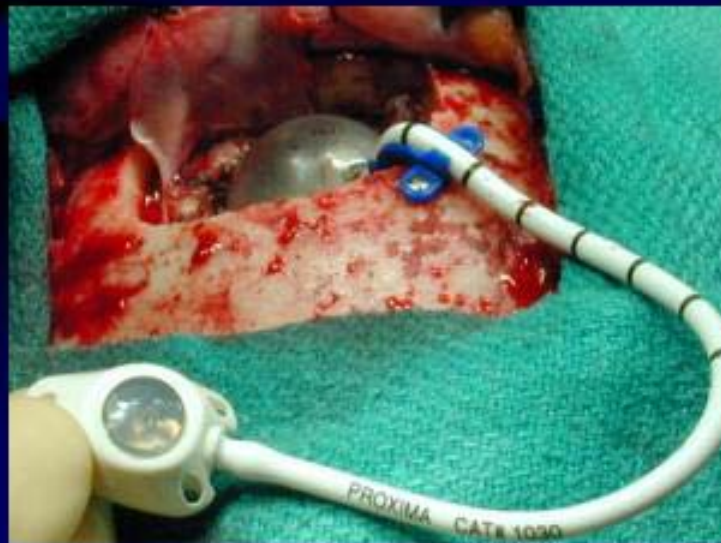

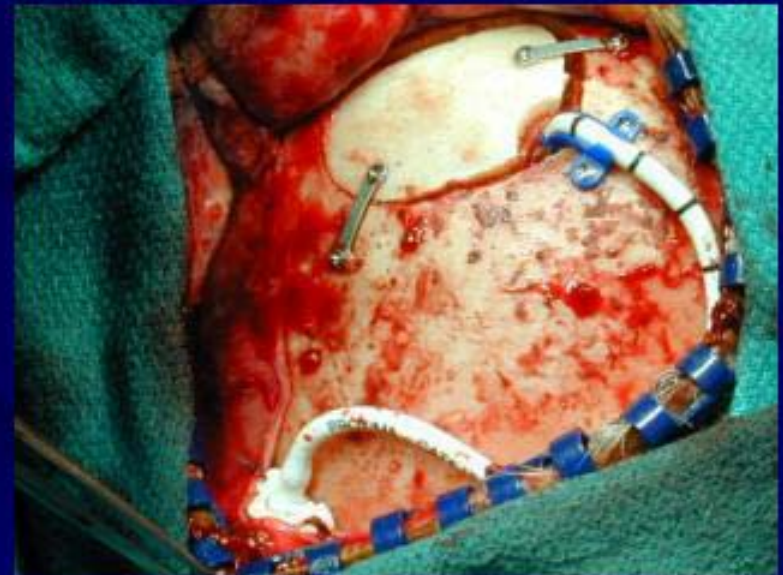

Image Guided Craniotomy: **Debulking and Implants**

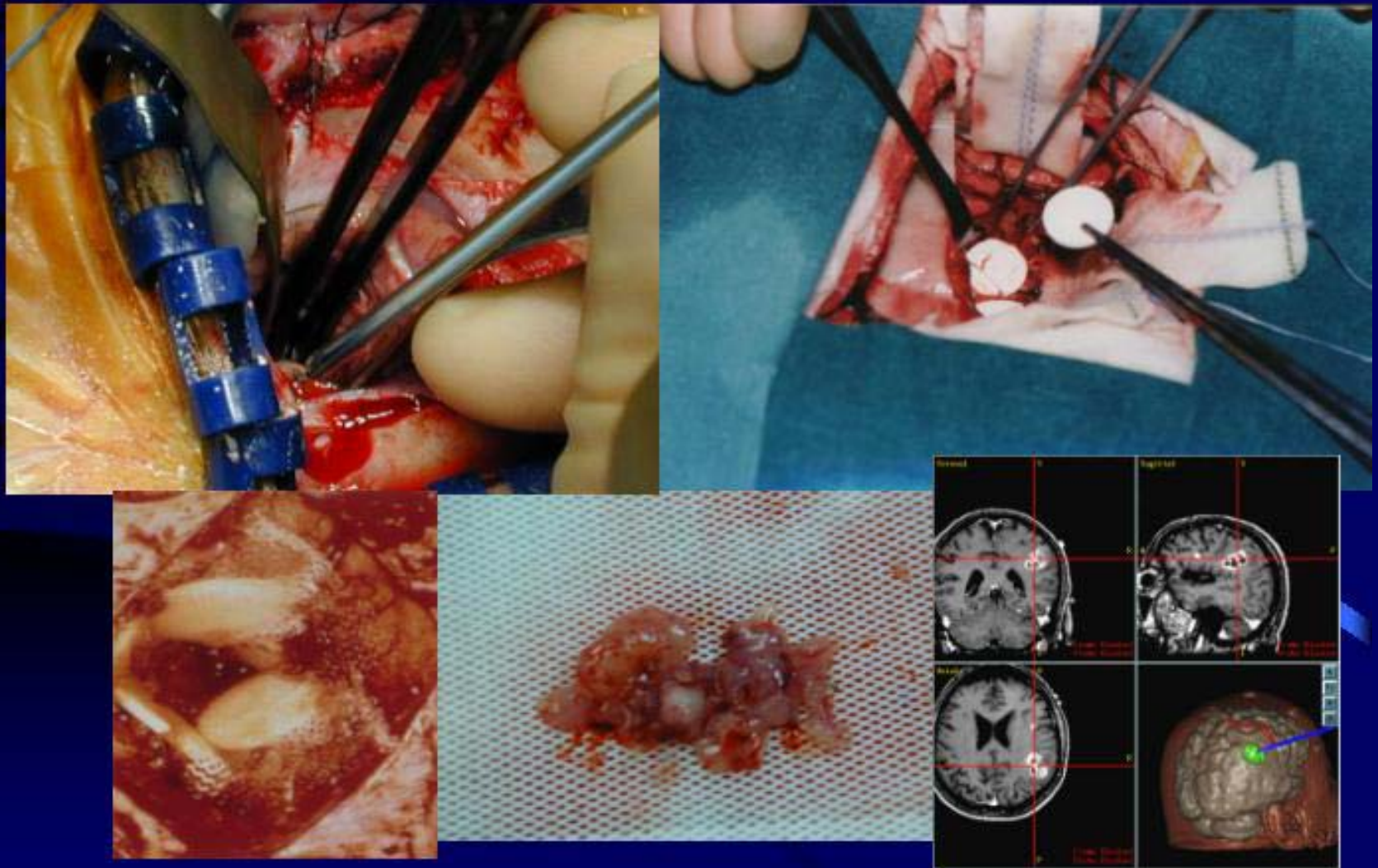

Image Guided Therapy

Equipment modification for real-time tracking



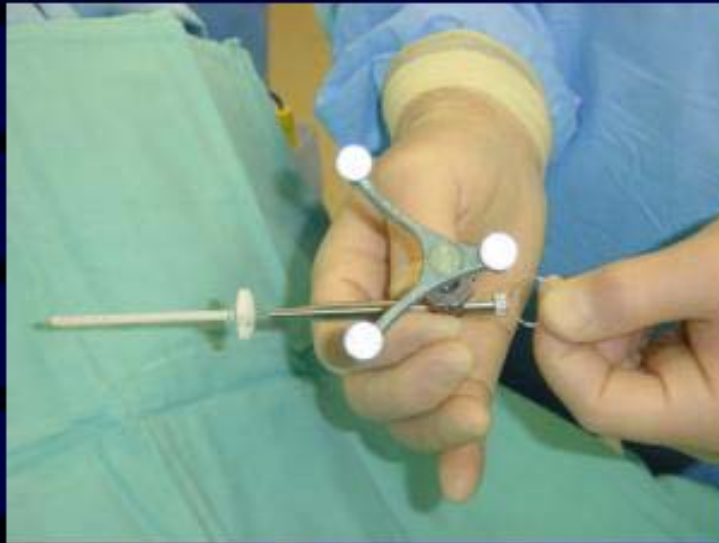

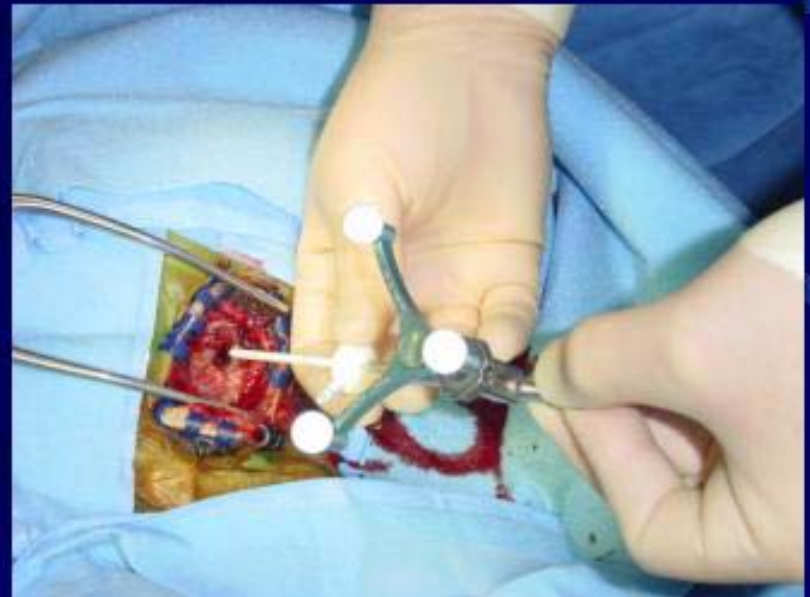

Direct Cranial Fixation for Image Guidance – Awake Craniotomy



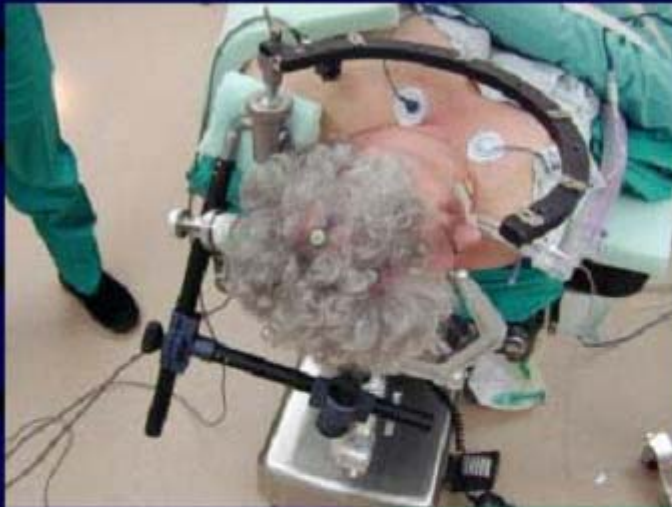

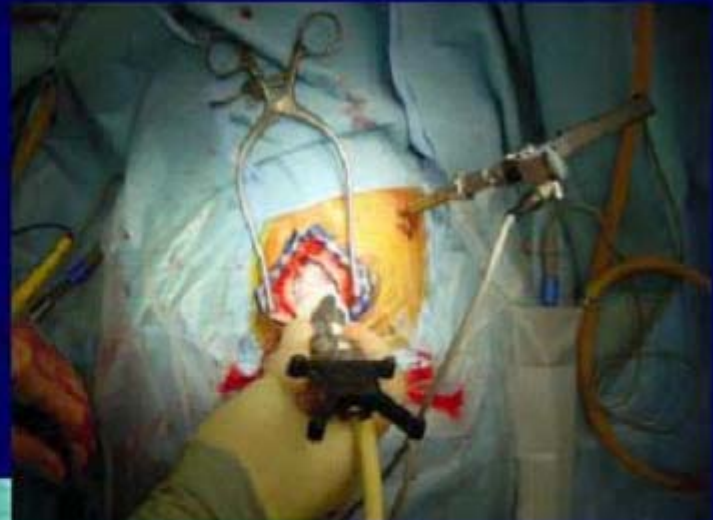

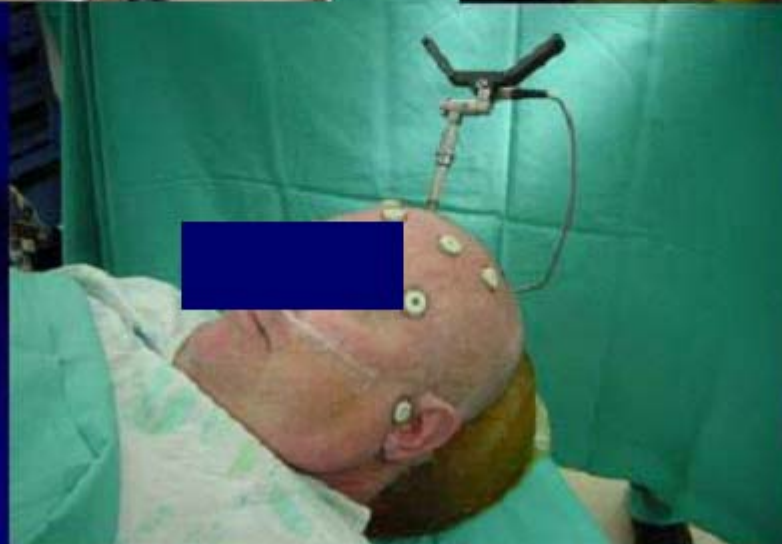

Delivery of Genetic Material to the Central Nervous System

Image Guidance



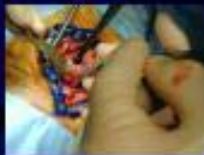

Macroscopic delivery

Injection

Infusion

Particle delivery

Regional electroporation



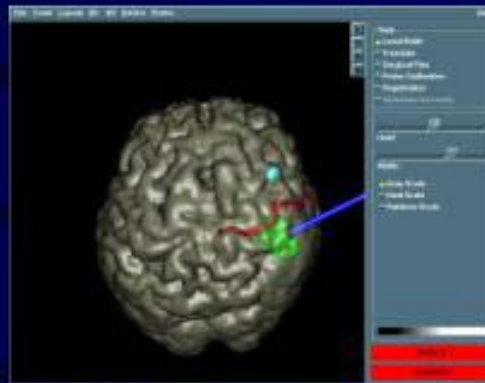

Site Specific Delivery



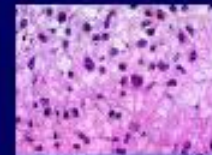

Cellular level (transfection)

Vectors

Cell-mediated

Effectors

Promoters

Transcription factors

Immunomodulation

Treatment of CNS Disease:



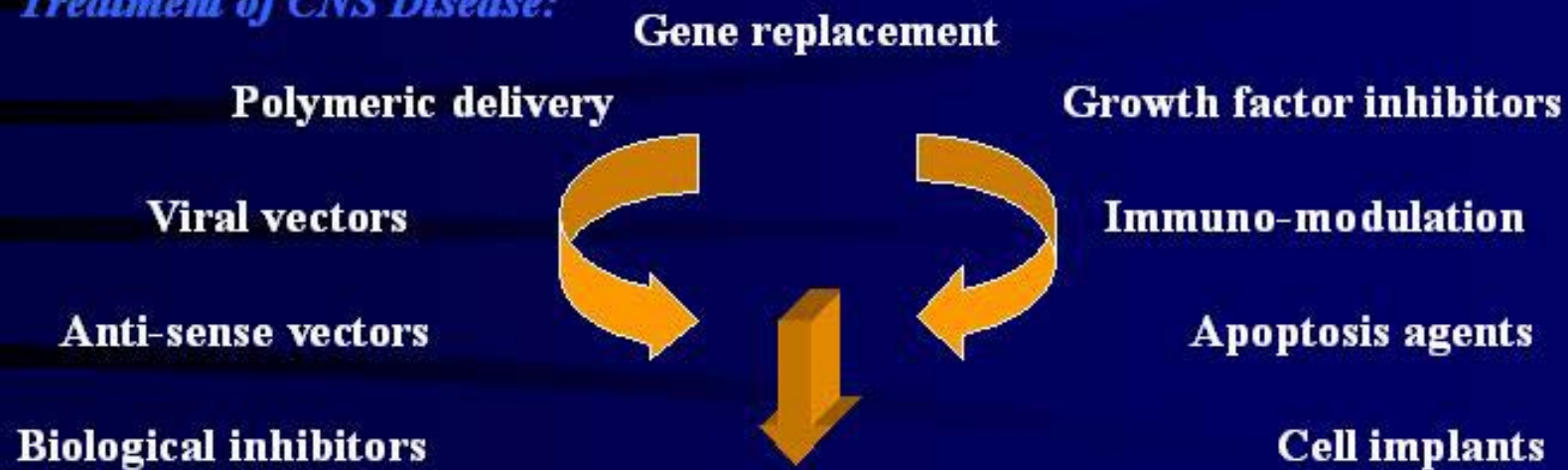

Neurosurgery

Image Guidance



Treatment

Targetted CNS Delivery





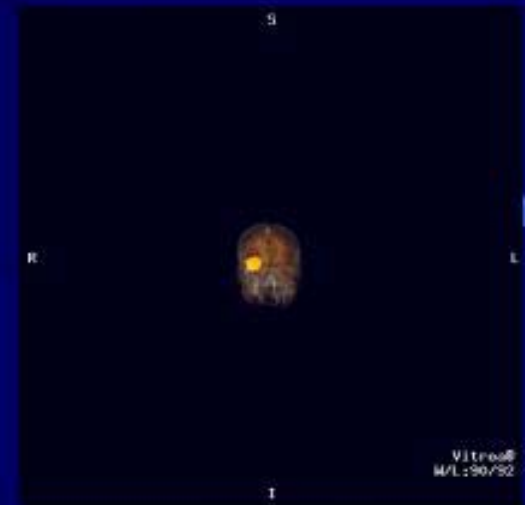

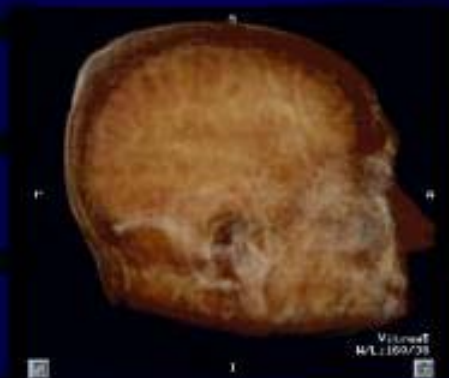

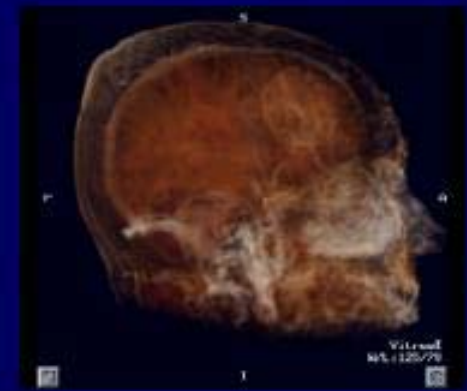

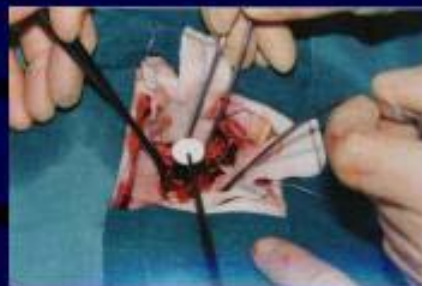

2084 ?



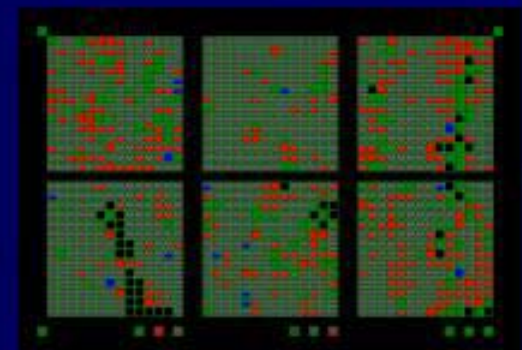

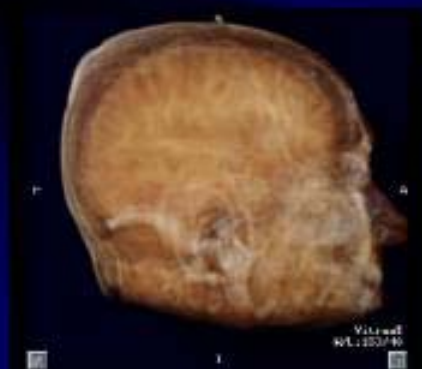

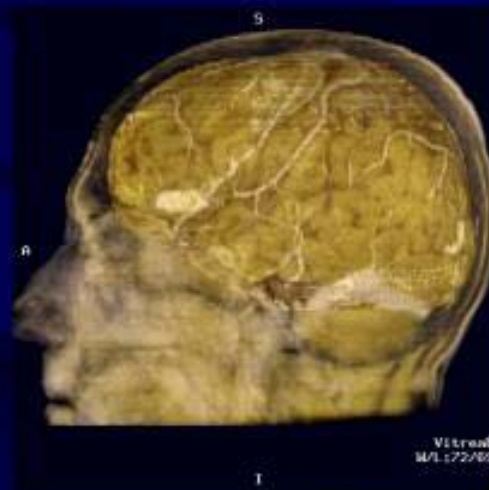

Thank you.

